→ SINUS LIFT BY LATERAL APPROACH WITH PIEZOSURGERY® AFTER 15 YEARS WE RE-DEFINE THE PROTOCOL



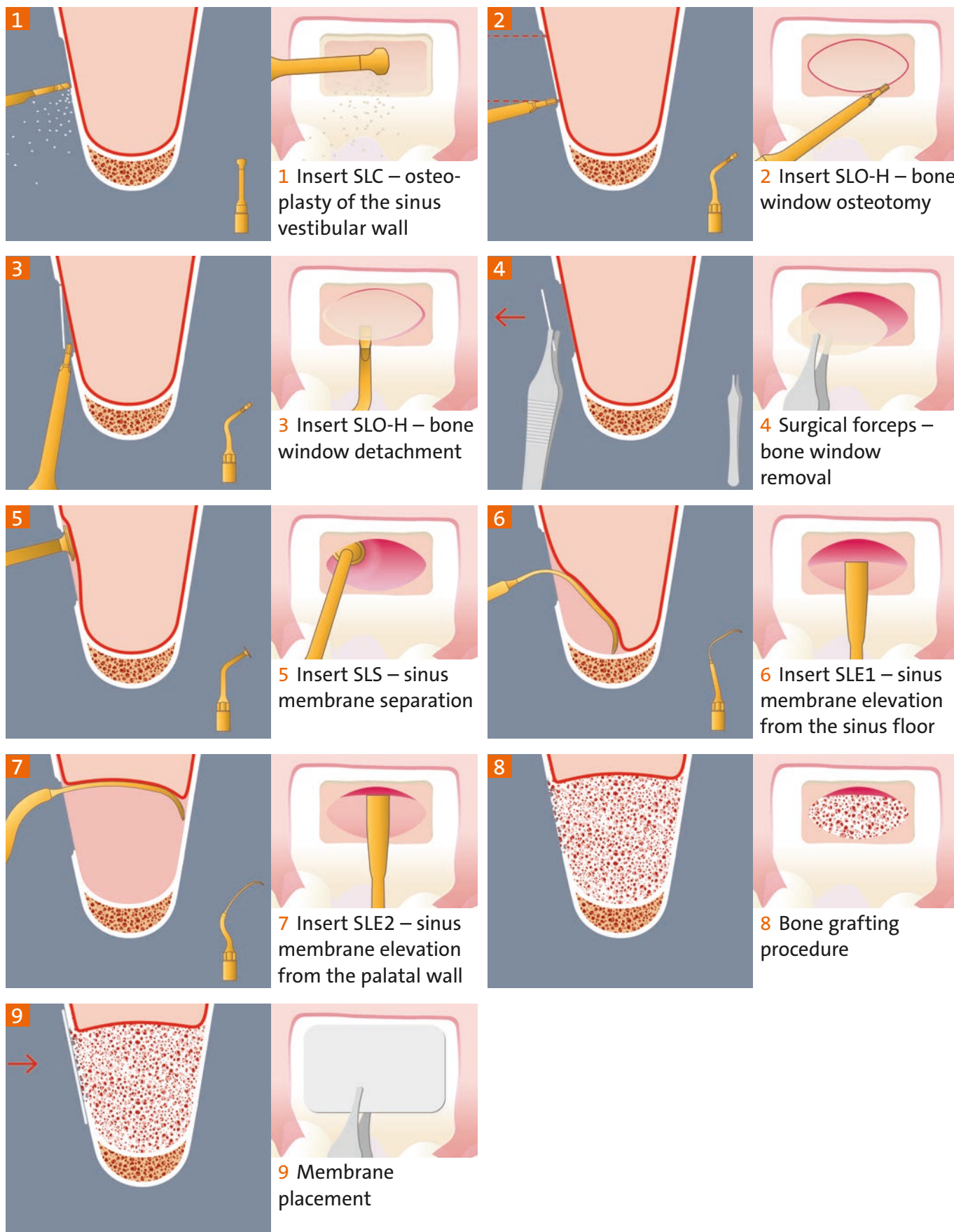

➤ REVISITED SINUS LIFT BY LATERAL APPROACH CLINICAL CASE



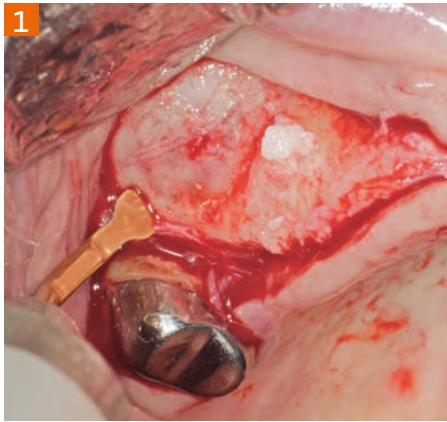

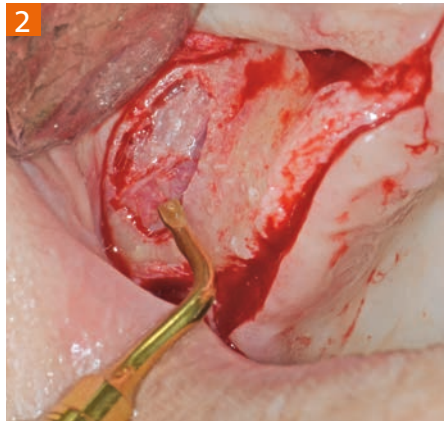

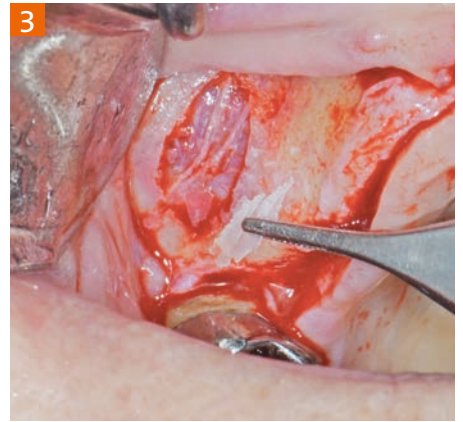

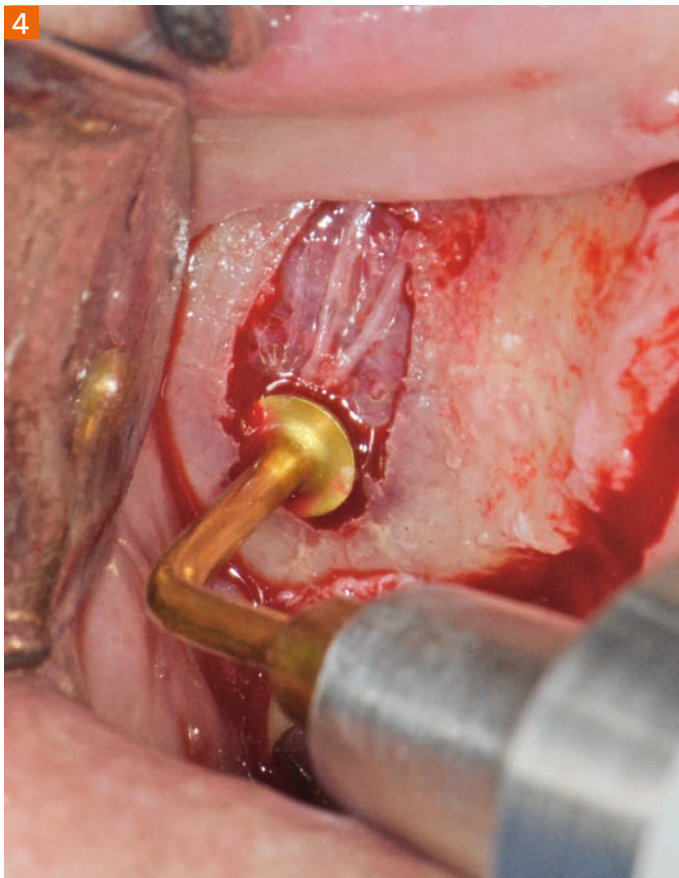

1 sinus vestibular wall consumption and sinus cavity identification (dark colour)

2 bony window osteotomy

3 bony window removal

4 sinus membrane separation from the bony window margins

5 beginning of the sinus membrane elevation from the sinus floor

6 finalization of the sinus membrane elevation from the palatal wall

7 bone grafting procedure

